Encefalite herpética em paciente com CEC de nasofaringe

Herpetic Encephalitis in a Patient with Nasopharynx SCC

de Sá CE¹, Cruz FJ², del Giglio A³

A 41-year-old male patient presented with altered mental status and generalized seizures after completion of a protocol combining radiation therapy and cisplatin for a recently diagnosed poorly differentiated nasopharynx squamous cell carcinoma (SCC) with basaloid features. A brain MRI showed abnormal enhancement of the temporal lobes bilaterally in the T2/flair sequence (Panel A) and after gadolinium administration, there was intense gyral enhancement in the same topography (Panel B arrows). A CSF examination demonstrated positive HSV serologies for IgG and IGM and increased protein levels. The patient received high-dose parenteral acyclovir for 21 days with clinical improvement and was discharged from the hospital with anti-seizure medications and with residual behavioral changes (aggressiveness).

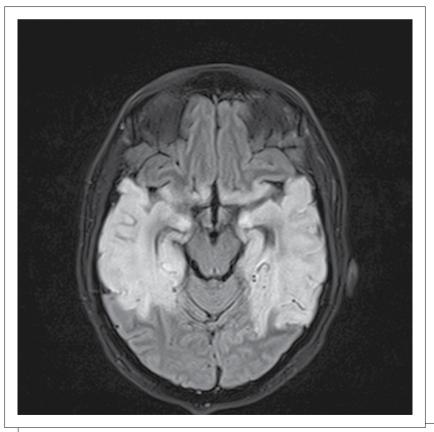

Panel A. Brain MRI showing abnormal enhancement of the temporal lobes bilaterally in the T2/ flair sequence

| Palavras-chave

Encefalite, Encefalite Viral, Encefalite por Herpes Simples, Radioterapia, Quimioterapia

| Keywords

Encephalitis, Encephalitis Viral, Encephalitis, Herpes Simplex, Radiotherapy, Chemotherapy

¹Residente de Oncologia do IBCC

- ² Doutor e Coordenador da Equipe de Oncologia do IBCC
- ³ Livre Docente e Professor titular da Disciplina de Oncologia e Hematologia da FM ABC

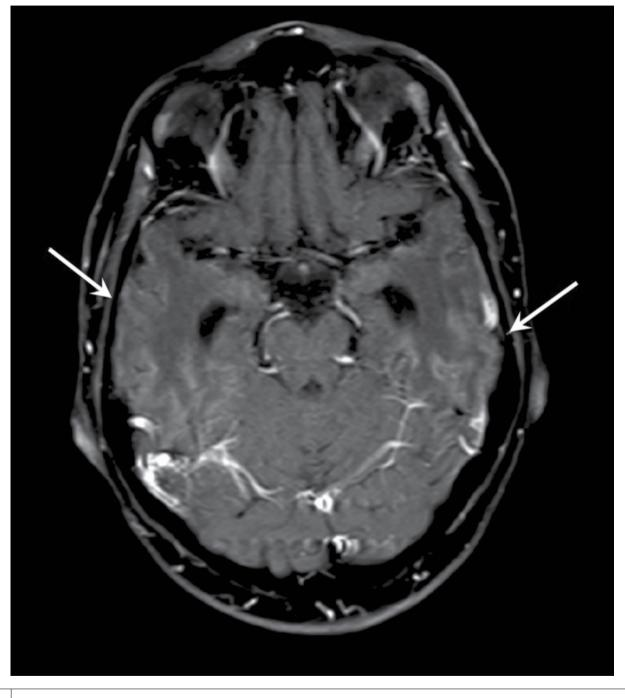

Panel B. After gadolinium administration, there was intense gyral enhancement in the temporal lobes bilaterally in the T2/flair sequence (arrows)