



# Small cell neuroendocrine carcinoma with adenocarcinoma and high grade squamous intraepithelial neoplasia of the cervix

Guralarasan Gurubalan<sup>1</sup> , Amber Parwaiz<sup>1</sup> , Surabhi Ajit<sup>1</sup> Tarun Kumar<sup>1</sup> , Madhu Kumari<sup>1</sup> , Punam Bhadani<sup>1</sup>

**How to cite:** Gurubalan G, Parwaiz A, Ajit S, Kumar T, Kumari M, Bhadani P. Small cell neuroendocrine carcinoma with adenocarcinoma and high grade squamous intraepithelial neoplasia of the cervix. Autops Case Rep [Internet]. 2023;13:e2023452. https://doi.org/10.4322/acr.2023.452.

## **ABSTRACT**

Neuroendocrine neoplasm (NEN) of the cervix is a malignant tumor and is classified into low and intermediate-grade neuroendocrine tumor (NET), and high-grade small cell neuroendocrine carcinoma (SCNEC), and large cells neuroendocrine carcinoma (LCNEC). SCNEC of the cervix is an Infrequent tumor with an incidence of less than 1% of all gynecological malignancies. It is characterized by small to medium-sized tumor cells with scant cytoplasm and neuroendocrine differentiation. Most cases of SCNEC of the cervix manifest in pure forms, and only cases show coexisting, non-neuroendocrine component of HPV-associated adenocarcinoma or squamous cell carcinoma. In this report, reviewing the literature, we present one such unique case of SCNEC of the cervix with adenocarcinoma and high-grade squamous intraepithelial neoplasia.

#### **Keywords**

Adenocarcinoma, Human Papillomavirus Viruses, Neuroendocrine Tumors, Squamous Intraepithelial Lesions

## **INTRODUCTION**

Neuroendocrine neoplasms (NEN) are malignant tumors arising from neuroendocrine cells commonly found in the gastrointestinal tract, pancreas, and lungs.<sup>1</sup> These cells are of fetal neuroectodermal origin and have an immunohistochemical profile similar to endocrine cells.<sup>2</sup> Due to their endocrine nature, NENs may be able to secrete hormones and are therefore called functional, whereas NENs that do not secrete are considered non-functional.<sup>2</sup> According to WHO 2020 genital tract, neuroendocrine neoplasms involving the female genital tract except the ovary are categorized into Neuroendocrine tumors (NET), small cell neuroendocrine carcinomas (SCNEC), large cell neuroendocrine carcinoma admixed with neuroendocrine

carcinoma.<sup>3</sup> Approximately 1% of all cervical cancers are attributed to small-cell neuroendocrine carcinoma.<sup>3</sup> Most of these cases manifest as pure forms, while only 4% of tumors are linked to coexisting adenocarcinoma.<sup>3</sup> Among cervical malignancies, adenocarcinoma comprises 5% of cases, while neuroendocrine neoplasms (NEN) are infrequent, making up less than 1% of all gynecological malignant tumors. Carcinoma, mixed with neuroendocrine carcinoma, is even more uncommon.<sup>3</sup> Nearly all cases of cervical cancer are linked to the presence of the human papillomavirus (HPV), which is detected in an overwhelming 99.7 percent of cervical cancer cases.<sup>4</sup> Squamous cell carcinoma and adenocarcinoma are the predominant histologic subtypes of cervical cancer, accounting for approximately 70 percent and 25 percent of cases,

<sup>&</sup>lt;sup>1</sup> All India Institute of Medical Sciences, Patna, Bihar, India



respectively.<sup>5</sup> Cervical neuroendocrine carcinomas are frequently linked to the Human Papilloma Virus, which is also believed to play a role in the progression of the tumor.<sup>6</sup> The average recurrence-free and overall survival has been calculated to be approximately 16 months and 48 months, respectively.7 On extensive literature search on PubMed, Medline, and Scopus, we found a total of 20 cases of Neuroendocrine neoplasm with Nonneuroendocrine carcinoma reported to date and only one case of this unique combination of Neuroendocrine neoplasm with adenocarcinoma and high-grade squamous intraepithelial lesion (HSIL). This article presents a highly uncommon and distinctive case involving a mixed malignant tumor discovered in the cervix. The tumor comprises three distinct components: neuroendocrine carcinoma, adenocarcinoma, and HSIL. This extraordinary combination distinguishes this case from others, making it a noteworthy case for additional investigation.

#### **CASE REPORT**

A 75-year-old female patient presented with complaints of vaginal bleeding persisting for one month, accompanied by lower abdominal pain. Physical examination revealed a cervical growth measuring approximately 2.2x2 cm. A cervical biopsy showed a tumo arranged in sheets and nests, separated by fibrovascular septa. The tumor cells exhibited moderate nuclear pleomorphism, hyperchromatic round to ovoid nuclei, inconspicuous nucleoli, and scant cytoplasm (Figure 1A). Mitotic activity was 15 to 20 mitotic figures per 10 high-power fields. Immunohistochemistry (IHC) yielded positive results for pancytokeratin (PanCK) (Figure 1B), Non-Specific Enolase (NSE) (Figure 1C), Synaptophysin, and high ki-67 proliferation index (Figure 1D) while negative for Chromogranin, p40, p63, and vimentin. Based on the histopathological and

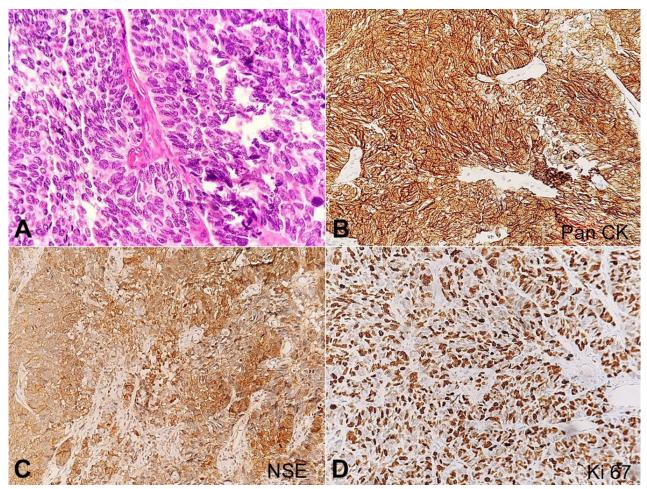

**Figure 1.** Photomicrographs of the cervical biopsy. **A** – Tumor arranged in sheets and nest separated by thin fibrovascular septa. Tumor cells show moderate pleomorphism, hyperchromatic nuclei, round to ovoid nuclei, inconspicuous nuclei and scant to moderate cytoplasm (H&E 400x); **B** – On IHC, tumor cells are positive for PanCK (100x); **C** – NSE (100x); **D** – High Ki-67 proliferation index (100x).

IHC findings, a diagnosis of small-cell neuroendocrine carcinoma was rendered.

The patient underwent a radical hysterectomy. Gross examination revealed a circumferential greywhite growth, measuring 2.2x2x1.5cm, involving the cervix and obliterating the endocervical canal. The microscopy revealed a collision tumor. One tumor component was arranged in sheets and nests, consisting of round to ovoid cells with high nuclear-tocytoplasmic ratios and a scant amount of cytoplasm, indicative of neuroendocrine differentiation. Other components consist of an infiltrating tumor arranged in a glandular pattern exhibiting moderate pleomorphism, vesicular chromatin, and a moderate amount of cytoplasm consistent with adenocarcinoma morphology. IHC showed positive staining for CK7 in the adenocarcinoma component (Figure 2A-B). Furthermore, the overlying squamous lining showed high-grade squamous intraepithelial lesion (HSIL) (Figure 2D). Diffuse p16 staining (Figure 2C) was observed in both the adenocarcinoma component and overlying dysplastic squamous epithelium.

Following a radical hysterectomy, the patient's treatment plan was initiated with a course of chemotherapy comprising etoposide and cisplatin. Notably, the patient has exhibited satisfactory progress and a favorable medical status throughout the subsequent four-month period.

#### **DISCUSSION**

In 1972, the initial documentation of cervical neuroendocrine neoplasms (NENs) was provided by Albores-Saavedra et al.<sup>8</sup> The specific origin of cervical neuroendocrine neoplasms (NENs) needs to be fully understood.<sup>9</sup> Nonetheless, it is believed that argyrophilic

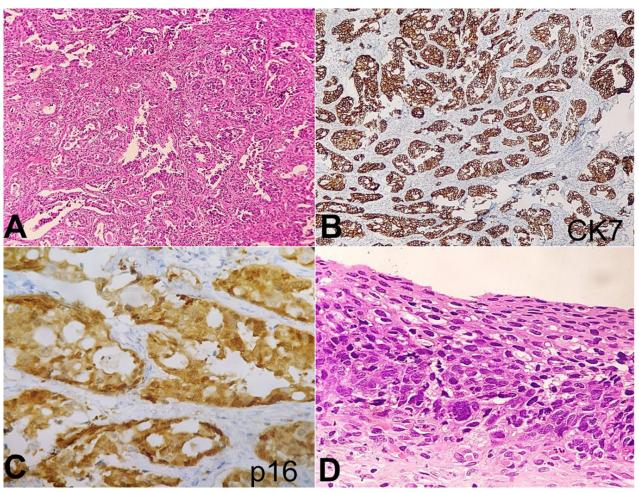

**Figure 2.** Photomicrograph of the Cervix. **A** – Tumor cells are arranged in infiltrative glands having vesicular chromatin and a moderate amount of cytoplasm (H&E 100x); **B** – CK7 staining in adenocarcinoma component (100x); **C** – Diffuse p16 staining (400x); **D** – Overlying squamous lining shows HSIL (H&E 400x).

cells present in the epithelium of both the ectocervix and endocervix may serve as a potential precursor for developing NENs.9 SCNEC is the predominant subtype among cervical neuroendocrine neoplasms (NENs), accounting for approximately 80% of the cases. 10,11 It represents less than 1% of all female reproductive system malignancies. 10 Only a limited number of cases involving the cervix's neuroendocrine neoplasms (NEN) have been documented to exhibit coexisting adenocarcinoma. This case, characterized by the coexistence of adenocarcinoma and neuroendocrine carcinoma, was called mixed adeno-neuroendocrine carcinoma. 12 Each component, adenocarcinoma and neuroendocrine carcinoma, constitutes more than 30% of the overall tumor. 12 The primary type of tumor observed is a small cell neuroendocrine tumor (NET), predominantly found in its pure form. However, approximately 4% of cases are linked to adenocarcinoma.<sup>13</sup> Clinically, the cervix's neuroendocrine neoplasms (NEN) manifest as symptoms such as vaginal bleeding after menopause, abnormal vaginal discharge, spotting after sexual intercourse, and the presence of a cervical mass (Table 1).<sup>13</sup>

In our case, the patient presented with vaginal bleeding. The age of presentation in our patient, who is 75 years old, stands out as unusual compared to the typical age range of 25 to 65 years observed in most reported cases (Table 1) involving mixed neuroendocrine carcinoma (NEC) with other carcinoma. The fact that the patient's age at presentation is atypical adds uniqueness to our findings. Diagnosing cases that involve both

neuroendocrine and non-neuroendocrine tumors simultaneously can pose a challenge. Neuroendocrine tumors (NETs) display positive staining for specific markers, including synaptophysin (SNP), chromogranin (CG), CD56 (N-CAM), and neuron-specific enolase (NSE).8 At least two markers are required to confirm a NET diagnosis, with SNP and CD56 being the most sensitive.8 Research studies have indicated that approximately 60% of cases show negative staining for synaptophysin and chromogranin, while about 33% display negative staining for neuron-specific enolase.8 Our case exhibited positive staining for both synaptophysin and NSE, confirming neuroendocrine differentiation. Conversely, adenocarcinoma is an invasive epithelial tumor characterized by atypical cells exhibiting glandular differentiation and distinct features such as hyperchromatic nucleus and pleomorphism. Additionally, the identification of mitotic figures and infiltration into the cervical stroma further supports the diagnosis of adenocarcinoma.14 The most frequently observed nonneuroendocrine component is adenocarcinoma of the typical HPV-associated type. On the other hand, the neuroendocrine component is typically represented by neuroendocrine carcinomas.3 Similar to cervical squamous cell carcinomas and adenocarcinomas, most high-grade neuroendocrine neoplasms of the cervix have been found to contain high-risk human papillomavirus (HPV) DNA<sup>15</sup> Specifically, the HPV-16 and HPV-18 subtypes are commonly detected in these cases. 15 In our case, the neoplastic component of adenocarcinoma

**Table 1.** Reported cases of neuroendocrine neoplasm with non-neuroendocrine carcinoma

Ref	# of Cases	Age (Y)	Neuroendocrine tumor	Non-neuroendocrine carcinoma	HPV status
17	1	57	LCNEC	Adenocarcinoma	p16 positive
18	1	42	SCNEC	Adenocarcinoma and HSIL	p16 positive
19	1	56	NEC	Adenocarcinoma	p16 positive
20	1	36	SCNEC	Squamous cell carcinoma	p16 positive
21	1	65	SCNEC	Adenocarcinoma in situ	p16 positive
22	1	59	NEC	Adenocarcinoma	p16 positive
23	2	35, 38	NEC	Adenocarcinoma	p16 positive
24	1	34	LCNEC	Signet ring cell carcinoma	HPV16/18 by ISH
25	1	31	LCNEC	Mucinous adenocarcinoma	p16 positive
26	10	25-48	NEC	Adenocarcinoma (7 cases)	p16 positive
				Squamous cell carcinoma (2 cases)	
				Adenosquamous cell carcinoma (1 case)	

Y= years

and high-grade squamous intraepithelial lesion (HSIL) showed immunohistochemical expression of p16, suggesting the role of HPV in pathogenesis. HSIL is characterized by abnormal squamous cells and is closely associated with human papillomavirus (HPV) infection. It's important to note that although not all HSIL cases will develop into cancer, HSIL itself is recognized as a precancerous lesion. As a result, aggressive treatment approaches are typically employed to manage HSIL.<sup>16</sup> Among the different histological variants, NEC is the most aggressive type, with 5-year survival rates as low as 35%, highlighting its more unfavorable prognosis than other types. Recurrences are predominantly observed within the initial 2-year period following the diagnosis. Given the uncommon nature of this form of cervical malignancy, there is currently no established personalized treatment regimen specifically tailored for pure neuroendocrine carcinomas or mixed neuroendocrine non-neuroendocrine neoplasms. Clinicians typically adopt multimodal strategies that draw upon treatment protocols utilized for neuroendocrine carcinomas of the lung. 13 The Society of Gynecologic Oncology (SGO) has recently formulated guidelines for women with cervix neuroendocrine carcinomas, suggesting a multimodal approach involving neoadjuvant chemotherapy based on etoposide and platinum agents.13

# **CONCLUSION**

Given a common causal relationship between HPV infection and cervical tumors, coexisting lesions of cervical and glandular lesions (in situ and invasive) are not so uncommon. However, this case represents a unique cervical tumor encompassing small-cell neuroendocrine carcinoma, adenocarcinoma, and HSIL. Combining these components adds to the case's complexity and highlights the importance of thorough sampling and pathological examination to demonstrate each component in a resected specimen. Further research and studies are warranted to understand better the pathogenesis, prognosis, and optimal treatment approaches for this uncommon condition.

#### **REFERENCES**

1. Hallet J, Law CHL, Cukier M, Saskin R, Liu N, Singh S. Exploring the rising incidence of neuroendocrine

- tumors: a population-based analysis of epidemiology, metastatic presentation, and outcomes. Cancer. 2015;121(4):589-97. http://dx.doi.org/10.1002/cncr.29099. PMid:25312765.
- Pape UF, Berndt U, Müller-Nordhorn J, et al. Prognostic factors of long-term outcome in gastroenteropancreatic neuroendocrine tumours. Endocr Relat Cancer. 2008;15(4):1083-97. http://dx.doi.org/10.1677/ERC-08-0017. PMid:18603570.
- 3. Höhn AK, Brambs CE, Hiller GGR, May D, Schmoeckel E, Horn LC. 2020 WHO Classification of Female Genital Tumors. Geburtshilfe Frauenheilkd. 2021;81(10):1145-53. http://dx.doi.org/10.1055/a-1545-4279. PMid:34629493.
- Walboomers JM, Jacobs MV, Manos MM, et al. Human papillomavirus is a necessary cause of invasive cervical cancer worldwide. J Pathol. 1999;189(1):12-9. http://dx.doi. org/10.1002/(SICI)1096-9896(199909)189:1<12::AID-PATH431>3.0.CO;2-F. PMid:10451482.
- Ries LAG, Melbert D, Krapcho M, et al. (eds.). 1975-2004
  Previous Version SEER Cancer Statistics [Internet];
  2007 [cited 2023 June 15]. Available from: https://seer.cancer.gov/archive/csr/1975\_2004/index.html.
- Alejo M, Alemany L, Clavero O, et al. Contribution of Human papillomavirus in neuroendocrine tumors from a series of 10,575 invasive cervical cancer cases. Papillomavirus Res. 2018;5:134-42. http://dx.doi. org/10.1016/j.pvr.2018.03.005. PMid:29555602.
- 7. Tempfer CB, Tischoff I, Dogan A, et al. Neuroendocrine carcinoma of the cervix: a systematic review of the literature. BMC Cancer. 2018;18(1):530. http://dx.doi.org/10.1186/s12885-018-4447-x. PMid:29728073.
- Albores-Saavedra J, Gersell D, Gilks CB, et al. Terminology of endocrine tumors of the uterine cervix: results of a workshop sponsored by the College of American Pathologists and the National Cancer Institute. Arch Pathol Lab Med. 1997;121(1):34-9. PMid:9111090.
- 9. Kurman RJ. Blaustein's Pathology of the Female Genital Tract. Cham: Springer Science & Business Media; 2013.
- Salvo G, Gonzalez Martin A, Gonzales NR, Frumovitz M. Updates and management algorithm for neuroendocrine tumors of the uterine cervix. Int J Gynecol Cancer. 2019;29(6):986-95. http://dx.doi.org/10.1136/ijgc-2019-000504. PMid:31263021.
- Kumar T, Nigam JS, Kumari M, Swati, Pandey J. Cervical Neuroendocrine Carcinoma: a rare Case Report. Cureus. 2021;13(6):e15532. http://dx.doi.org/10.7759/ cureus.15532. PMid:34269772.
- 12. Kitajima T, Kaida S, Lee S, et al. Mixed adeno(neuro) endocrine carcinoma arising from the ectopic gastric mucosa of the upper thoracic esophagus. World J Surg Oncol. 2013;11(1):218. http://dx.doi.org/10.1186/1477-7819-11-218. PMid:24139488.

- 13. Gardner GJ, Reidy-Lagunes D, Gehrig PA. Neuroendocrine tumors of the gynecologic tract: a Society of Gynecologic Oncology (SGO) clinical document. Gynecol Oncol. 2011;122(1):190-8. http://dx.doi.org/10.1016/j. ygyno.2011.04.011. PMid:21621706.
- 14. Talia KL, Oliva E, Rabban JT, Singh N, Stolnicu S, McCluggage WG. Grading of endocervical adenocarcinomas: review of the literature and recommendations from the International Society of Gynecological Pathologists. Int J Gynecol Pathol. 2021;40(2, Suppl 1):S66-74. http://dx.doi.org/10.1097/PGP.0000000000000741. PMid:33570864.
- 15. Castle PE, Pierz A, Stoler MH. A systematic review and meta-analysis on the attribution of human papillomavirus (HPV) in neuroendocrine cancers of the cervix. Gynecol Oncol. 2018;148(2):422-9. http://dx.doi.org/10.1016/j. ygyno.2017.12.001. PMid:29248196.
- Khieu M, Butler SL. High grade squamous intraepithelial lesion [Internet]. StatPearls Publishing; 2022 [cited 2023 May 30]. Available from: https://www.ncbi.nlm.nih.gov/books/NBK430728/.
- 17. Xu F, Yu Q, Wan D, Zhang Y. Cervical adenocarcinoma admixing with large cell neuroendocrine carcinoma: a rare case report. Asian J Surg. 2022;45(12):2932-3. http://dx.doi.org/10.1016/j.asjsur.2022.06.109. PMid:35778245.
- 18. Okabe A, Ishida M, Noda Y, et al. Small-cell neuroendocrine carcinoma of the cervix accompanied by adenocarcinoma and high-grade squamous intraepithelial lesion. Diagn Cytopathol. 2022;50(10):E285-8. http://dx.doi.org/10.1002/dc.24997. PMid:35652304.
- Teoman G, Ersoz S. Mixed endocervical adenocarcinoma and high-grade neuroendocrine carcinoma of the cervix: a case report. Indian J Pathol Microbiol. 2021;64(1):174-6. http://dx.doi.org/10.4103/IJPM.IJPM\_1006\_19. PMid:33433435.
- 20. Kaushal S, Mathur SR, Kumar S. Coexisting squamous cell carcinoma and high-grade neuroendocrine carcinoma,

- small cell type: a rare collision in cervix. BMJ Case Rep. 2018;2018:bcr-2017-223127. http://dx.doi.org/10.1136/bcr-2017-223127.
- 21. Nishiumi Y, Nishimura T, Kashu I, et al. Adenocarcinoma in situ admixed with small cell neuroendocrine carcinoma of the cervix: A case report with cytological features. Diagn Cytopathol. 2018;46(9):752-5. http://dx.doi.org/10.1002/dc.23940. PMid:29656585.
- 22. Cavalcanti MS, Schultheis AM, Ho C, et al. Mixed Mesonephric Adenocarcinoma and High-grade Neuroendocrine Carcinoma of the Uterine Cervix: Case Description of a Previously Unreported Entity With Insights Into Its Molecular Pathogenesis. Int J Gynecol Pathol. 2017;36(1):76-89. http://dx.doi.org/10.1097/PGP.000000000000000306. PMid:27532149.
- 23. Ramalingam P, Malpica A, Deavers MT. Mixed endocervical adenocarcinoma and high-grade neuroendocrine carcinoma of the cervix with ovarian metastasis of the former component: a report of 2 cases. Int J Gynecol Pathol. 2012;31(5):490-6. http://dx.doi.org/10.1097/PGP.0b013e31824735a5. PMid:22833092.</jrn>
- Varma KR, Dabbs DJ. Cervical Carcinoma With Divergent Neuroendocrine and Gastrointestinal Differentiation. Int J Gynecol Pathol. 2018;37(5):488-91. http://dx.doi. org/10.1097/PGP.0000000000000438. PMid:28863067.
- 25. Hao H, Itoyama M, Tsubamoto H, Tsujimoto M, Hirota S. Large cell neuroendocrine carcinoma of the cervix associated with intestinal variant invasive mucinous adenocarcinoma. Pathol Int. 2011;61(1):55-7. http://dx.doi.org/10.1111/j.1440-1827.2010.02606.x. PMid:21166946.
- 26. Emerson RE, Michael H, Wang M, Zhang S, Roth LM, Cheng L. Cervical Carcinomas With Neuroendocrine Differentiation: A Report of 28 Cases With Immunohistochemical Analysis and Molecular Genetic Evidence of Common Clonal Origin With Coexisting Squamous and Adenocarcinomas. Int J Gynecol Pathol. 2016;35(4):372-84. http://dx.doi.org/10.1097/PGP.000000000000000254. PMid:26630233.

This study was carried out at All India Institute of Medical Sciences, Patna, Bihar, India.

**Authors' contributions:** Amber Parwaiz was responsible for the conceptualization, literature review, interpretation, writing and editing. Guralarasan Gurubalan was responsible for the data collection, literature review, writing initial draft. Surabhi Ajit was responsible for the interpretation, critical review, editing. Tarun kumar was responsible for the literature review, critical review, editing. Madhu Kumari was responsible for the critical review, revision. Punam Bhadani was responsible for the feedback and supervision.

**Ethics statement:** Informed and signed consent was taken from the patient

**Conflict of interest:** The authors have no conflict of interest to declare.

**Financial support:** The authors declare that no financial support was received.

**Submitted on:** August 23<sup>rd</sup>, 2023 **Accepted on:** September 17<sup>th</sup>, 2023

# Correspondence

Amber Parwaiz

All India Institute of Medical Sciences, Department of Pathology, First Floor, Administrative Block, Patna, Bihar, India

Phone: +91 7087310465 amberparwaiz@gmail.com