

## Image in Focus

## Neuro-toxoplasmosis and fatal necrotizing cerebellitis

Gabriele Gaggero<sup>1</sup> (b), Michela Campora<sup>2</sup> (b), Beatrice Dose<sup>3</sup> (b), Davide Taietti<sup>4</sup> (b), Antonio Vena<sup>5</sup> (b), Emanuele Delfino<sup>5</sup> (b)

How to cite: Gaggero G, Campora M, Dose B, Taietti D, Vena A, Delfino E. Neuro-toxoplasmosis and fatal necrotizing cerebellitis. Autops Case Rep [Internet]. 2022;12:e2021363. https://doi.org/10.4322/acr.2021.363

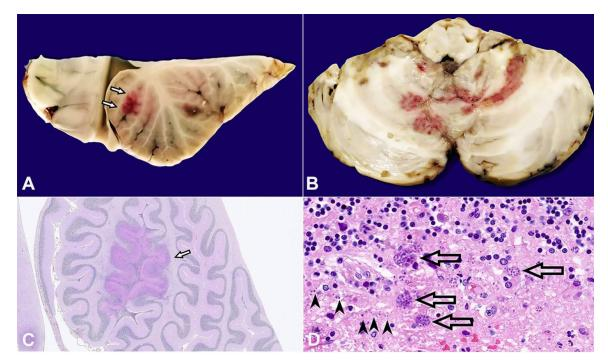

**Figure 1. A** – Cerebellar cutting (after formalin fixation): sagittal cut shows reddish friable area involving cerebellar folia (arrows); **B** – Axial cut shows reddish softened areas involving both cerebellar hemispheres and the cerebellar vermis; **C** – Microscopic view: at low magnification (Periodic Acid Schiff, magnification: 5x), a more intensely stained area is observed at the level of the cerebellar folia (arrow); **D** – Microscopic view: at higher magnification (H&E, magnification: 60x), this cerebellar area shows - at the transition between the granular layer and the molecular layer - the presence of necrosis and dark round corpuscles, consistent in size and morphology with Toxoplasma, both in the pseudocystic bradyzoite form (arrows) and in the dispersed/single tachyzoite form (arrowheads).

Toxoplasma gondii is an obligate intracellular parasite (Protozoa family), generally hosted by cats and transmitted to humans by contact or eating undercooked infected meat. Infected individuals are usually asymptomatic, but immunocompromised persons may be severely affected: central nervous system (CNS) involvement by Toxoplasma is a typical complication of HIV/AIDS patients. It is the leading

<sup>&</sup>lt;sup>5</sup> Ospedale Policlinico San Martino, IRCCS, Infectious Diseases Unit, Genova, Italy



<sup>&</sup>lt;sup>1</sup> Ospedale Policlinico San Martino, IRCCS, Anatomic Pathology Unit, Genova, Italy

<sup>&</sup>lt;sup>2</sup> Ospedale Santa Chiara, Division of Anatomical Pathology, Trento, Italy

<sup>&</sup>lt;sup>3</sup> Università di Genova, Scuola di Scienze Mediche e Farmaceutiche, Department of Integrated Surgical and Diagnostic Sciences (DISC), Division of Anatomic Pathology, Genova, Italy

<sup>&</sup>lt;sup>4</sup> Azienda Socio Sanitaria Territoriale (ASST) Ospedale Maggiore, Anatomic Pathology Unit, Crema, Italy

infectious cause of focal space-occupying lesions in the hemispheres and basal nuclei.<sup>1</sup> However, a subtentorial toxoplasmosis with evolution into necrotizing cerebellitis is an exceedingly rare occurrence.<sup>2,3</sup>

The photos above refer to a 43-year-old South-American female presented to resume HIV antiretroviral therapy, voluntarily interrupted 3 years before. On admission, she showed headache and ataxia, arisen in the preceding days, a reason for further investigations. Bacterial and viral tests were negative, excluding HIV (1.3x10<sup>6</sup> copies/mL on cerebrospinal fluid); however, the magnetic resonance (MR) revealed a cerebellar enhancing with leptomeningeal spread and mass effect compression of the 4<sup>th</sup> ventricle and mesencephalic duct, which by anatomical location explains the neurological symptoms. MR features were compatible with an infectious hypothesis and other differential diagnoses (CNS lymphoma, glial neoplasms and demyelinating processes). The infectious hypothesis was clinically preferred, so intravenous broad-spectrum antibiotic therapy was administered: despite an initial benefit, the patient's neurological condition worsened again, and she died quickly before any further diagnostic/ therapeutic steps could be taken.

CNS examination, during the autopsy, revealed a dark red area on the cerebellar surface corresponding, at sagittal and horizontal cutting, to a 5 cm large reddish zone involving both cerebellar hemispheres and the vermis (Figures 1A and 1B). Histological examination confirmed the inflammatory/infectious nature of the lesion, excluding all the aforementioned hypotheses' list. The presence of multiple abscesses with widespread parenchymal necrosis was observed, configuring a necrotizing cerebellitis (Figure 1C), with leukocytic inflammatory involvement also of the adjacent leptomeninges, confirming the MR findings; at higher magnification, multiple pseudocysts enclosing numerous hyperchromic corpuscles consistent with bradyzoites of Toxoplasma were observed at the transition between the cerebellar granular layer and the molecular layer. Single corpuscles dispersed in the parenchyma, consistent with the tachyzoite form of Toxoplasma, were also present (Figure 1D). From a strictly light microscopy point of view, such corpuscles lead to the differential diagnosis between three different protozoal infections: Malaria (Plasmodium falciparum), Toxoplasmosis (Toxoplasma gondii) and Trypanosomiasis (African

trypanosomiasis by Trypanosoma brucei and South American trypanosomiasis by Trypanosoma cruzi, also known as Chagas' disease).<sup>4</sup> Malaria can be ruled out because it requires the presence of corpuscles even in parasitized blood cells, which was absent, as were the necrotic/histiocytic intraparenchymal microfoci (so-called Durck's granulomas). On the other hand, Trypanosomiasis must be taken into consideration, not only for the corpuscles' morphology, but also for the epidemiological data (patient's South American origin) and for the Trypanosoma capability to cause necrotizing multifocal encephalitis in patients HIV/ AIDS.<sup>5</sup> However, it should be emphasized that CNS Trypanosoma cruzi infection usually requires the presence of amastigotes parasites in the glial and neuronal cells cytoplasms,<sup>4</sup> which were instead histologically absent. PCR examination on paraffinembedded tissue definitively confirmed it to be Toxoplasma.

## **Keywords**

Central Nervous System Infections; Central Nervous System Protozoal Infections; Toxoplasmosis, Cerebral; Cerebellar Diseases.

## REFERENCES

- Vidal JE. HIV-related cerebral toxoplasmosis revisited: current concepts and controversies of an old disease. J Int Assoc Provid AIDS Care. 2019;18:2325958219867315. http://dx.doi.org/10.1177/2325958219867315. PMid:31429353.
- 2. Emeka EU, Ogunrin AO, Olubunmi A. Cerebellar toxoplasmosis in HIV/AIDS: a case report. West Afr J Med. 2010;29(2):123-6. PMid:20544640.
- 3. Wang ZD, Wang SC, Liu HH, et al. Prevalence and burden of Toxoplasma gondii infection in HIV-infected people: a systematic review and meta-analysis. Lancet HIV. 2017;4(4):e177-88. http://dx.doi.org/10.1016/S2352-3018(17)30005-X. PMid:28159548.
- Chrétien F, Jouvion G, Wong KT, Sharer LR. Infections of the central nervous system. In: Gray F, Duyckaerts C, De Girolami U, editors. Escourolle and Poirier's manual of basic neuropathology. 6<sup>th</sup> ed. New York: Oxford University Press; 2019. p. 122-58.
- Rossi Spadafora MS, Céspedes G, Romero S, et al. Trypanosoma cruzi necrotizing meningoencephalitis in a Venezuelan HIV\*-AIDS patient: pathological diagnosis confirmed by PCR using formalinfixed- and paraffin-embedded-tissues. Anal Cell Pathol (Amst). 2014;2014:124795. http://dx.doi. org/10.1155/2014/124795. PMid:25763312.

This study carried out at the Ospedale Policlinico San Martino, IRCCS, Anatomic Pathology Unit, Genova, Italy.

**Authors' contributions:** Gabriele Gaggero was responsable for the macroscopic brain cutting and macro/ microscopic brain examination, and for conception, supervision and drafting of the article. Michela Campora was equally responsable for conception, supervision and drafting of the article. Beatrice Dose contributed to the macroscopic brain cutting, macroscopic brain examination and to the drafting of the article. Davide Taietti was responsible for the bibliography and image editing; he also contributed to the drafting of the article. Antonio Vena contributed to the drafting of the article. Emanuele Delfino contributed to the drafting of the article.

**Ethics statement:** Approved by the Ethics Committee on 31/01/2022 (Liguria Ethics Committee register number: 796/2021).

Conflict of interest: None.

Financial support: None.

**Submitted on:** February 4<sup>th</sup>, 2022 **Accepted on:** February 7<sup>th</sup>, 2022

Correspondence

Gabriele Gaggero Ospedale Policlinico San Martino, IRCCS, Anatomic Pathology Unit Largo Rosanna Benzi, 10, Postal Code 16132, Genova, Italy Phone: +390105555946 gabriele.gaggero@hsanmartino.it